



Management of Fractured front tooth - Lateral Incisor





Treatment plan;

RCT tooth no. 22 BONDED LiDiS2 E-max crown in 22

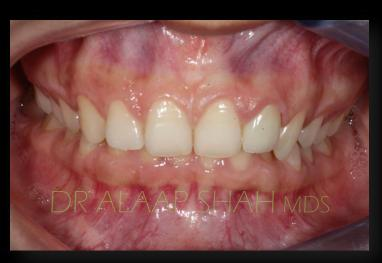

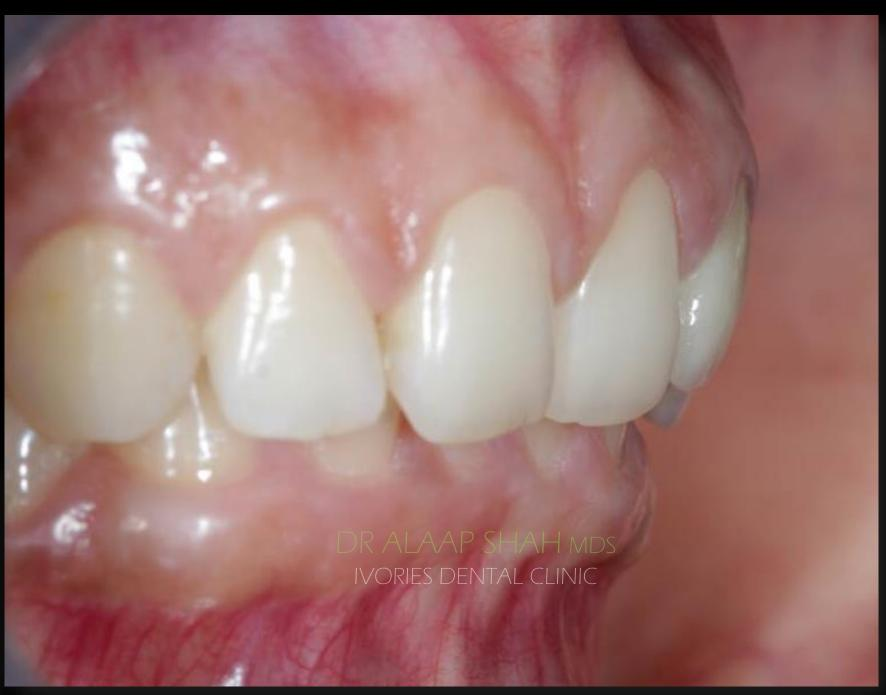

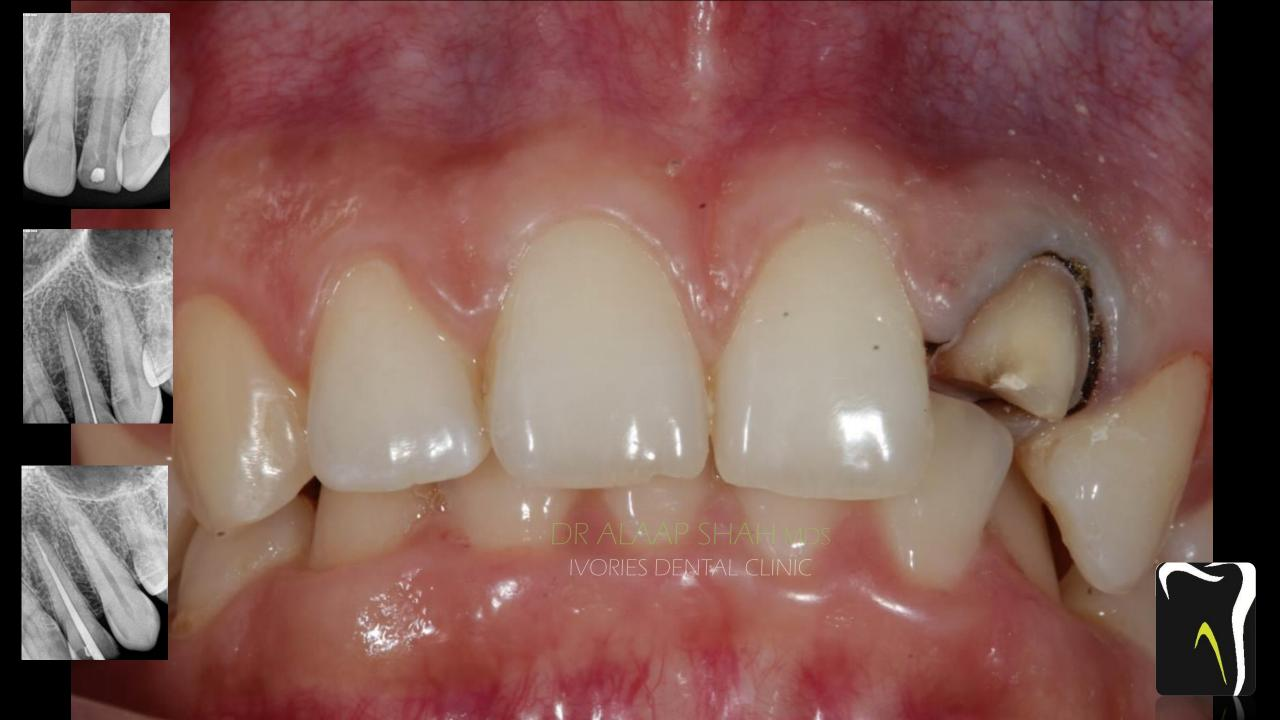

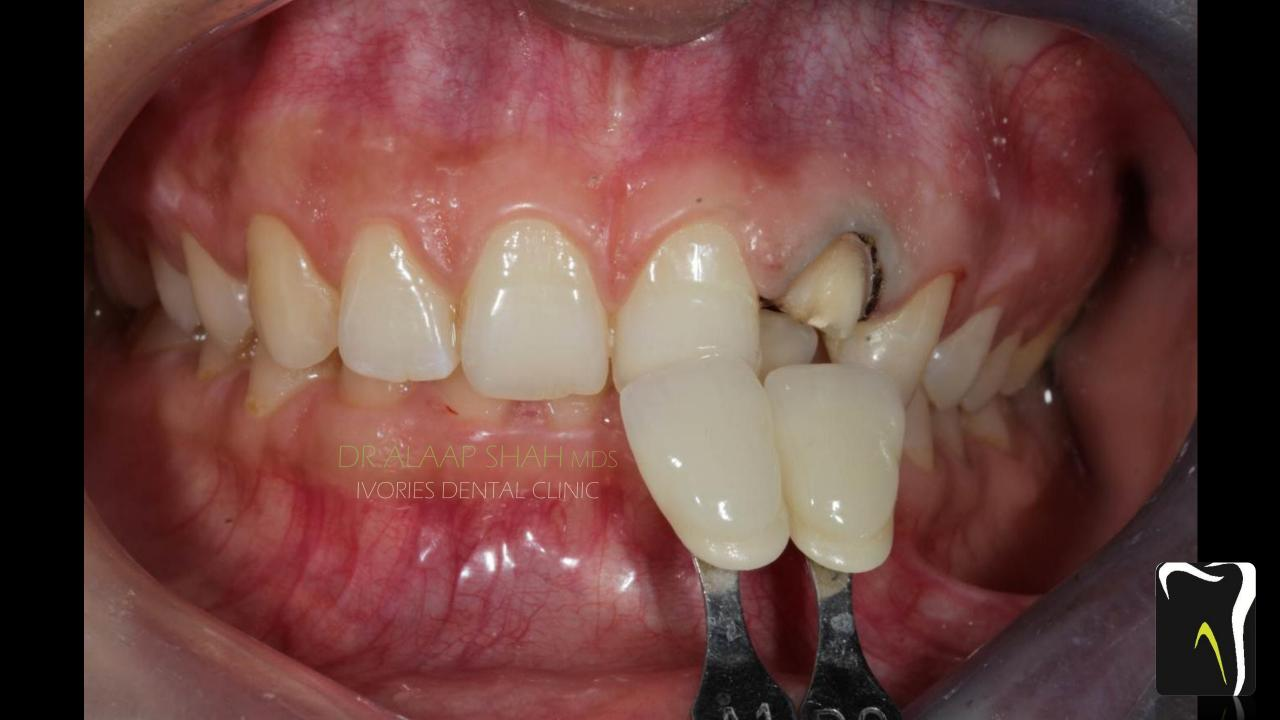

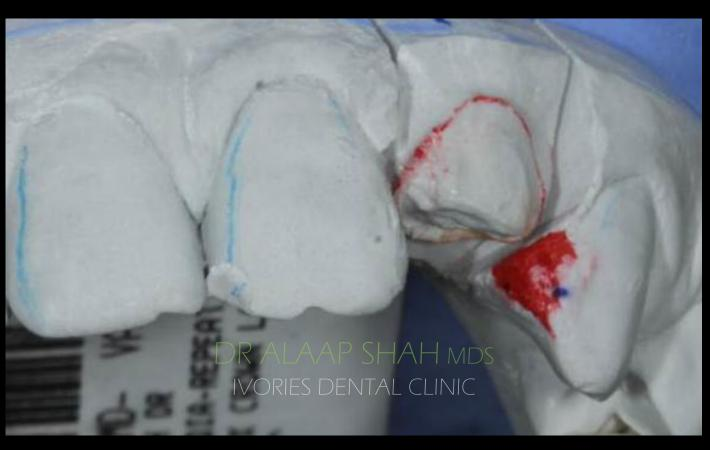

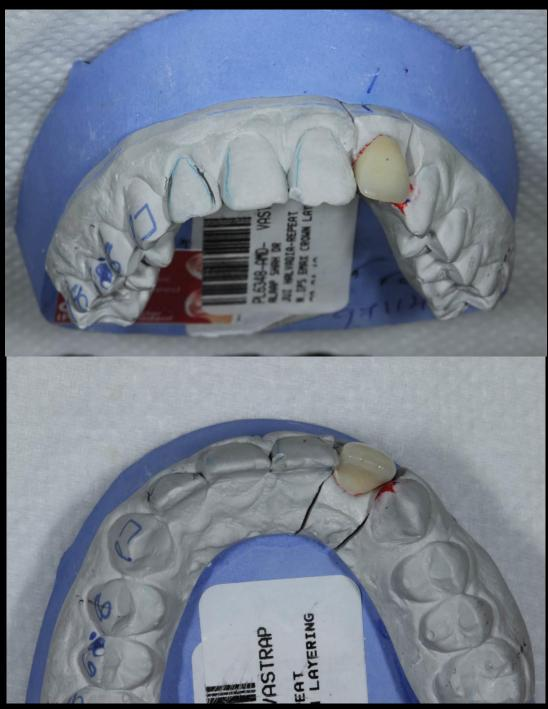

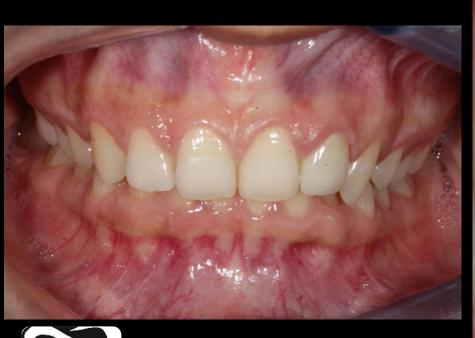

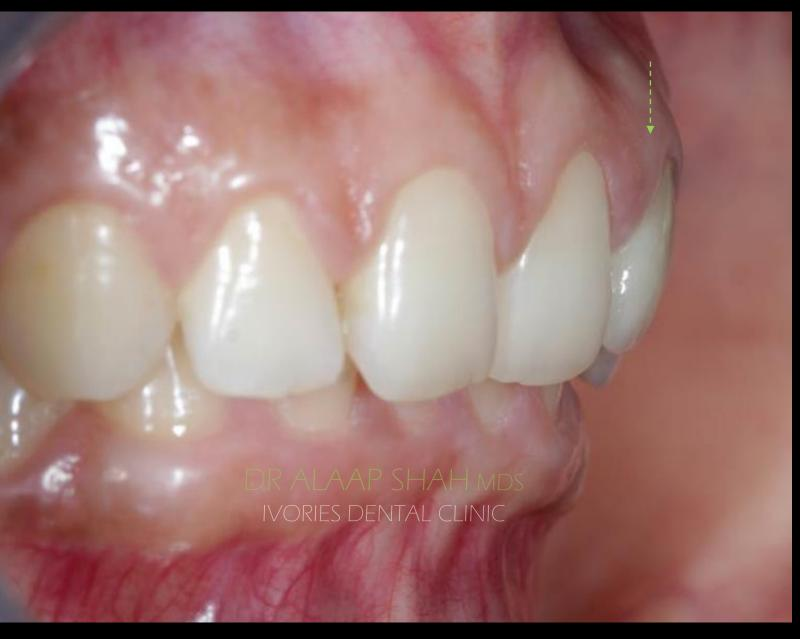

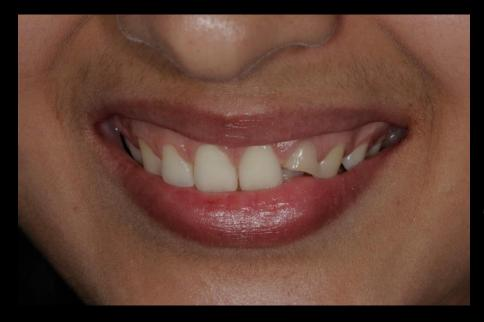

Capitalizing
On the
Power of bonded
Restorations

For compromised teeth without A post & core

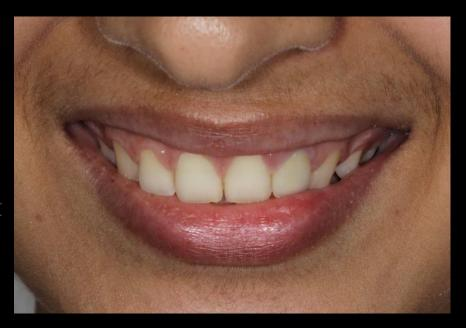

DR ALAAP SHAH MDS
IVORIES DENTAL CLINIC

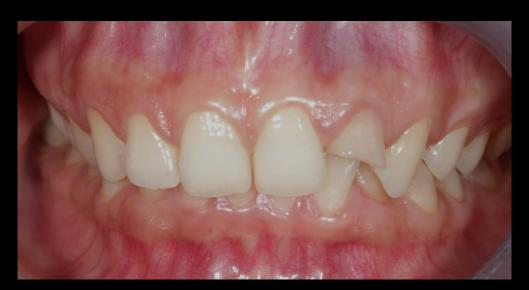



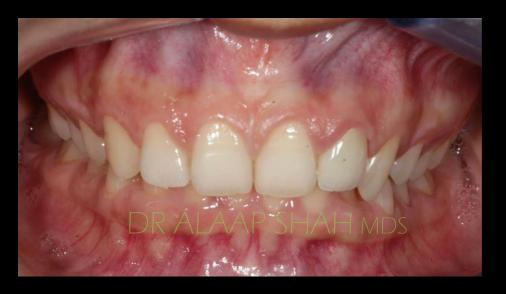

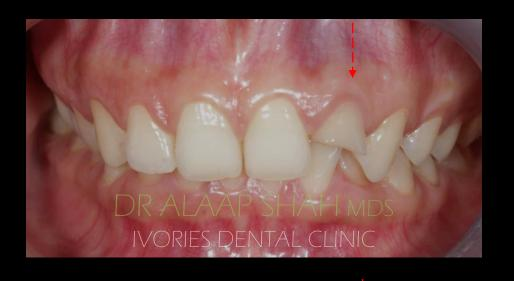



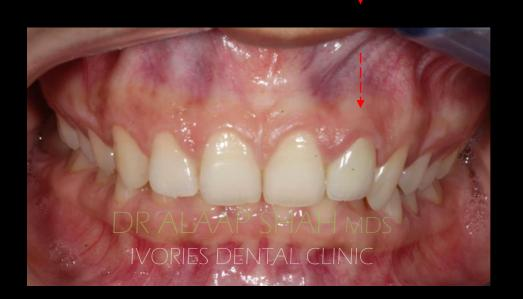



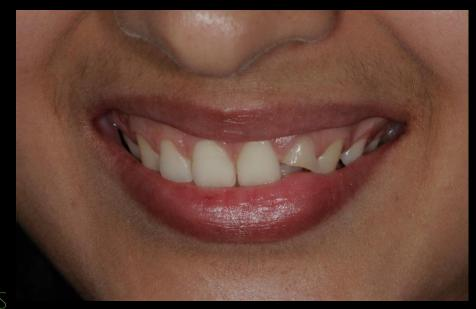

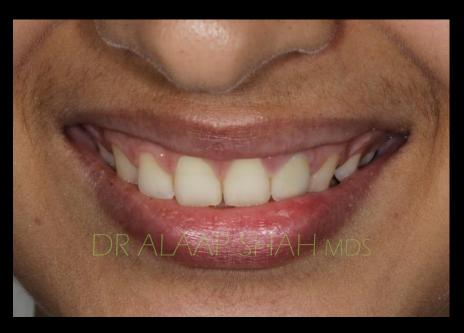

DR ALAAP SHAH MDS
Prosthodontist & Implantologist

+91 79 48000766 +91 9879936039

